

Annals of Case Reports & Reviews

Research Article

doi: 10.39127/2574-5747/ACRR:1000271 Huizenga R. Annal Cas Rep Rev: ACRR-271

Rapid Clinical Improvement in Ill COVID-19 Patients Treated with An NMN Cocktail

Robert Huizenga, MD*

Cedars Sinai Medical Center, USA

*Corresponding author: Robert Huizenga, MD, Cedars Sinai Medical Center, USA. Office phone:310 657 9191; Office Fax:310 657 9088.

Citation: Huizenga R (2021) Rapid Clinical Improvement in Ill COVID-19 Patients Treated with An NMN Cocktail. Annal Cas Rep Rev: ACRR-271.

Received Date: 11 August, 2021; Accepted Date: 24 August, 2021; Published Date: 31 August, 2021

Abstract

Background: Nicotinamide adenine dinucleotide (NAD+), a coenzyme found in every cell in the human body, is involved in hundreds of critical metabolic processes. However, as humans age, intracellular NAD+ levels decrease. This depletion appears may be exacerbated during complicated SARS-COV-2 infections impairing our antiviral defense systems and our ability to control inflammation.

Methods: Ten consecutive acutely-ill presumed SARS-CoV-2 infected patients older than 50 years were treated with overthe-counter nicotinamide mononucleotide (NMN), betaine, sodium chloride and zinc sulfate (NMN cocktail). Eight patients had positive nasopharyngeal SARS-CoV-2 nuclei acid amplification (NAA) test results, one patient was clinically diagnosed based on classic symptoms and one patient with multiple negative NAA tests was excluded. The COVID-19 patients were monitored with clinical evaluations, body temperatures and room air (RA) oxygen saturation (O2 sat) levels. Serial inflammatory cytokine measurements and chest X-rays (CXRs) were performed.

Results: Cases #1, 4, 7 and 10 were critically-ill with worsening O2 sats, pulmonary infiltrates and inflammation prior to administration of the NMN cocktail. Post-treatment, prompt clinical improvement was seen including fever resolution, rapid CXR improvement, dramatic drops in pneumococcal capsule carbohydrate antibody reactive protein (CRP) and IL-6 levels and unexpected prompt hospital discharge. No patient required Intensive Care Unit (ICU) care post treatment. Cases #5 and 8 had bilateral pneumonias (no prior CXRs) and cases #2 and 3 with failed trials of hydroxychloroquine (HCQ), azithromycin (AZ) and zinc (Zn) (no prior CXRs) exhibited a strong temporal relationship between NMN cocktail use and rapid clinical improvement. One patient (#6) improved with prompt fever and symptom resolution but after premature NMN cocktail discontinuation recurrent fever and transient pulmonary infiltrates were noted.

Summary: The NMN cocktail resulted in rapid and dramatic clinical and laboratory improvement in older persons with complicated SARS-CoV-2 infections. NMN with and without boosters deserves further study in elderly patients with complicated COVID-19 as this treatment has a strong molecular rationale for success, can be safely administered or ally at home and in critically ill hospitalized patients.

Introduction

One of the most transformative discoveries of the last decade is mammalian age reversal. Significant life span enhancement has been shown with anti-aging interventions targeting multiple unique mammalian signaling pathways. One promising anti-aging agent is NMN, an orally absorbed NAD+-boosting compound with remarkable abilities to reverse age-associated kidney, liver, brain, vascular, immune system decline and increase lifespan in mice [1]. NAD+ is in all living cells, most notably in breast milk, tomatoes and avocados, so it is considered a supplement. NAD+ has its own transmembrane transporter [2] and in Phase I and II human clinical trials, larger doses were found to be safe,

well tolerated and able to raise NAD+ levels in whole blood [3]. NAD+, the cell's hydrogen carrier, has been known for its role in reduction-oxidation (redox) reactions for decades [4]; more recently, it has emerged as a signaling molecule through its role as a substrate for several different families of enzymes, most notably the sirtuins. By modulating sirtuins, NAD+ controls hundreds of key processes from circadian rhythm to energy metabolism to DNA repair and cell survival, rising and falling depending on food intake, exercise, and the time of day [5]. Sirtuins also play a major role in immune functions – including our antiviral defense systems and our ability to optimally control inflammation [6,7]. However, intracellular NAD+ levels decrease with normal aging and appear to further deplete during SARS-CoV-2 infection [8,9].

In March 2020, I cared for a hospitalized SARS-CoV-2infected woman (patient #1) who progressed from a normal CXR and O2 sats to life threatening ARDS with markedly elevated CRP over several days. Due to strict hospital protocol, I was unable procure experimental Remdesivir or anti-IL6 drugs to treat her presumed cytokine storm. In my private internal medicine practice, I routinely monitor inflammation in older patients to assess the risk of cardiovascular diseases, frailty and decline of physical and cognitive function. I had repeatedly observed decreased cytokine levels on oral OTC NMN with three boosters to possibly further optimize sirtuin enzyme action (betaine to counter NAD+ inhibition by nicotinamide [10], sodium chloride to enhance NMN absorption [11] and Zn to up regulate nuclear factor erythroid 2-related factor 2 (Nrf2) function [12]. Therefore, with no other treatment options available and after signed informed consent from the patient and family, the NMN cocktail was administered. She promptly and dramatically improved within 48 hours [13]. Based on this surprising result, I used this NMN cocktail in every subsequent older acutely ill patient I cared for with presumptive COVID-19. The ensuing article entails a summation of the aforementioned case experience that was included in a total of 9 cases of COVID-19 infected patients I consecutively enrolled in a study to ascertain possible ways of treating patients with COVID-19 infection that could lead to a rapid and thorough improvement with oral over the counter (OTC) products with less potential side effects than standard intravenous treatments.

Methods

Ten consecutive individuals over the age of 50 years in my private practice with presumptive diagnosis of COVID-19 were treated with the OTC supplement NMN cocktail (EGA®) after signing written informed consent for their deidentified data being reported in a published case series.

The NMN cocktail (83cc) was mixed with 400cc of water and consumed fasting pre breakfast and dinner with the patients presumed bi-daily peaks of NAD+. Treatment was recommended for a minimum of 6 continuous days.

Four of the patients in this series were established patients, six were referrals by established patients (two being already hospitalized COVID-19 cases desiring a second opinion). No case was excluded.

Longitudinal information was entered based on review of prior hospital records and patient diaries of home temperature, O2 sats and the presence of other symptoms (cough, sore throat, shortness of breath, tight chest sensation, headache, diarrhea, rash or anosmia) as well as activity level (i.e. ambulatory vs. non-ambulatory). Ordering timely CXRs proved challenging as local outpatient facilities denied service for SARS-CoV-2 positive patients. Acute respiratory distress syndrome (ARDS) was defined as bilateral pulmonary opacities on chest radiograph, arterial hypoxemia (partial pressure of arterial oxygen [PaO2] to fraction of inspired oxygen [FiO2] ratio <300) (estimated here as O2 sat on room air ≤ 93%), and exclusion of cardiac failure [14].

Results: Patient characteristics

Eight patients had positive nasal-pharyngeal SARS-CoV-2 nucleic acid amplification (NAA) tests (Table 1). One patient (#3) had classic clinic presentation (cough, persistent daily fevers to $102^{\circ}F$, severe fatigue and anosmia). One patient (#9) with fever and persistent cough was ruled out for COVID-19 based on three negative nasal-pharyngeal SARS-CoV-2 NAA tests, one negative serologic test for antibodies directed against the virus (day 18 post symptom onset) together with a normal CXR and chest CT.

Patient #	1	2	3	4	5	6	7	8	10	9
Covid-19 Test	(+) PCR	(+) PCR	na	(+) PCR	(+) PCR	(+) PCR	(+) PCR	(+) PCR	(+) PCR	(-) PCR x 3
Age	55.1	60.6	72.2	79.3	52.4	78.7	61.4	59.6	62.0	56.7
Gender	F	M	F	M	F	М	F	М	M	М
Ethnicity	Caucasian	Caucasian	Caucasian	Caucasian	Hispanic	Hispanic	Hispanic	Hispanic	Caucasian	Caucasian
Exercise/Week	0	0	0	4	0	0	0	0	0	5
Job Physicality	0	0	0	0	1	1	0	0	0	0
Comorbidities										
BMI	30	26	24	24	29	29	26	28	24	25
Smoking Hx		past		past		past		current		
Diabetes			pre-DM2	DM2	pre-DM2	DM2	pre-DM2	pre-DM2	pre-DM2	
CAD			CAD	OSA		CAD, CABO	i			
HTN			HTN	HTN		HTN				
Medication		lipitor	diazide	metformin		metformin				
			crestor	lipitor		metropolol				
				lisinopril		benicar				
				allopurinol		lipitor				
Symptom onset	3/15/20	3/6/20	4/1/20	4/12/20	5/17/20	5/22/20	5/20/20	5/18/20	5/24/20	5/27/20
Symptoms	fever	fever	fever	fever	fever	fever	fever	fever	fever	fever
	cough	cough	cough	cough	cough	cough	cough	cough	cough	cough
		diarrhea	diarrhea			diarrhea	diarrhea		diarrhea	hoarseness
		HA	HA	Fatigue		nausea	nausea		Fatigue	
	chest tight	chest tight	chest tight		chest tight	dizzyness	chest tight	chest tight		
			anosmia	anosmia	anosmia	anosmia	anosmia		anosmia	
	bedridden	bedridden	bedridden	bedridden	bedridden	bedridden	bedridden	bedridden	bedridden	bedridden
				Convalesc						
	HC, A,	HC, A,	HC, A,	ent						
Prior treatment	Zinc	Zinc	Zinc	plasma					HC	

Table 1: Patient Characteristics.

Covid-19 infected patients were on average 65 years old with frequent co-morbidities – diabetes mellitus, pre-diabetes, coronary heart disease (CAD), hypertension (HTN) and body mass indexes (BMI) in the overweight category. Patients presented with fever, cough and lethargy leaving them for the most part bedridden; most reported anosmia and or diarrhea. Three individuals (#1, 2, 3) took prior HCQ, AZ and Zn or a six-day course of HCQ alone (#10). One individual (#4) received convalescent plasma.

All patients were acutely ill when treatment with the NMN cocktail was begun (range 5 to 34 days after the onset of Covid-19 symptoms) (Table 2). Two patients took

treatment for only three days. At onset of treatment, six of seven patients where a CXR could be obtained had bilateral pulmonary opacities (#1, 4, 5, 7, 8, and 10) - four (#1, 4, 8, and 10) had ARDS (Table 2 blue). One patient had a normal CXR (#6).

Serial CXRs from prior to the time of treatment were available in four cases (#1, 4, 7 and 10) - every case revealed worsening CXR appearance. Oxygenation status and inflammation markers in these critically ill cases also deteriorated immediately prior to the initiation of NMN cocktail treatment (Table 2 yellow).

Patient #	1	2	3	4	5	6	7	8	10
				Worsening					
				infiltrates,					
		Recurrent		hypoxia,		Severe Covid-			
	Worsening	fever, severe		cytokine	Double	19	Worsening	Double	Worsening
	infiltrates,	HA and CP	Persistent	levels and	pneumonia,	symptoms,	infiltrates,	pneumonia,	infiltrates,
	hypoxia,	several days	fever, cough,	new fever s/p	risk factors	risk factors	risk factors	risk factors	hypoxia,
	cytokine	after apparent	abnormal O2	convalescent	for poor	for poor	for poor	for poor	cytokine
Clinical Status:	levels	recovery	sat, lethargy	plasma	outcome	outcome	outcome	outcome	levels
Days of Symptoms	12	24	9	34	8	5	7	12	16
Consecutive days fever	12	1	14	8	10	2	7	9	15
Bilateral pulmonary infiltrate	yes	unknown	suspected	yes	yes	no	yes	yes	yes
ARDS	yes	unknown	unknown	yes	no	no	no	yes	yes
Worsening Infiltrates	yes	unknown	unknown	yes	unknown	no	yes	unknown	yes
Pre-Treatment Lab Values									
RA O2 sat %	84	95	94	<74	95	98	97	92/93	92/93
CRP	201	2.6	na	211	5.7	< 0.2	3.1	25	14.9
IL-6	54	na	na	19	23.1	13.3	17.4	29.7	59.2
Absolute lymphocytes	291	1100	na	920	1200	1300	1700	1400	1000
	Bilateral pulmona	ry infiltrates				HA - headache, (CP - chest pressu	re	
	Worsening bilater	al pulmonary infiltr	ates or ARDS at o	onset treatment					
	Cytokine levels a	t onset treatment co	onsistent with poor	r outcome (29) (30))				

Table 2: Pre-Treatment Patient Characteristics.

Patient Outcomes: Four patients required hospitalization, (one was treated in an emergency room then sent home). No patient required intubation. All patients fully recovered with no "post-COVID19" symptoms.

Fevers ran an average of nine continuous days pre NMN cocktail administration, resolving in all patients within 3 days (Table 3). Patients with bilateral pulmonary opacities (including the four with ARDS) exhibited prompt post-treatment clinical improvement (temperature resolution, dramatic drops in CRP and IL-6 levels, increases in absolute lymphocyte numbers and hospital discharge post treatment ≤ 5 days). Prompt CXR improvement was noted, specifically those with worsening bilateral pulmonary infiltrates (patients #1, 4, 7 and 10) and bilateral pulmonary infiltrates of unknown onset (patients #5, 8). In the two severely symptomatic outpatients with no CXRs, there was a strong temporal relationship between NMN cocktail use and prompt clinical improvement.

Patient #6, a 79-year-old man with multiple comorbidities, was symptomatic but had a normal CXR. He clinically improved after three days of treatment (resolution of fever, improved symptoms and lower inflammation biomarkers). Due to miscommunication, he stopped the NMN cocktail after just three days and he relapsed with recurrent fever (2 d later) and new bilateral pulmonary infiltrates (8 d later).

Observed Side Effects

Seven patients reported no adverse effects. Two patients complained of a caffeine-like jitteriness temporally associated with NMN cocktail ingestion that attenuated with repeated use (patient #1) and dose discontinuation after three days of treatment (patient #2). No other adverse changes were noted.

Patient #	1	2	3	4	5	6	7	8	10
Total duration treatment (d)	11	3	6	13	6	3	6	6	9
Duration Fever pre treatment (d)	12	1	14	8	10	2	7	9	15
Duration treatment till T< 99.3 (d)	2	1	2	2	3	2	3	3	2
CRP 3 d post treatment	-33%	-96%		-43%	19%	0%	87%	-60%	-19%
CRP 6 d post treatment	-87%			-85%	-49%	increased			
CRP 10 d post treatment	-96%			-100%	-98%	increased	-90%	-94%	-53%
IL6 3 d post treatment	-30%			-3%	-36%	-49%	136%	-41%	24%
IL6 6 d post treatment	-69%			-67%	-90%	47%			
IL6 10 d post treatment	-94%			-77%	-87%	-8%	-70%	-79%	354%
Abs lymphocye 3 d post	170%	18%		58%	0%	8%	24%	36%	-10%
Abs lymphocye 6 d post	275%			34%	0%	-15%			
Abs lymphocye 10 d post	319%			107%	25%	38%	106%	29%	10%
		Bilateral p	oulmonary	infiltrates					
		Decreasin	ng inflamati	on markers	or increas	sing absolut	e lyphocty	e count	

Table 3: Patient Outcomes.

Discussion

In this small consecutive series of elderly SARS-CoV-2 positive patients, including those with ARDS or deteriorating bilateral pneumonia, clinical improvement associated with NMN cocktail use was more rapid and thorough than expected compared comparably ill patients seen in recent observational compassionate care trials done at my local Los Angeles hospital [15,16].

NAD+ precursors boost depleted NAD+ levels and may thereby augment anti-viral defense systems as well as attenuate collateral anti-viral inflammation damage. Specifically, the poly-ADP-ribosyl polymerase (PARP) family of NAD+ dependent enzymes are directly involved in anti-viral and specifically anti-SARS-COV-2 innate immunity [17]. Some viruses, including SARS-CoV-2, have macro-domains to remove ADP-ribosylation from proteins apparently to disrupt cell signaling, DNA repair, gene regulation and apoptosis [18]-ample NAD+ stores are

needed to combat this. The sirtuin family of NAD+-dependent lysine deacylases, especially SIRT1, also have a broad-range of antiviral properties and are essential for successful viral recognition and control of replication [19].

NAD+ is also vital to control collateral damage from our anti-pathogen defense system-SIRT1 combats chronic inflammation [20] and along with SIRT2 it suppresses acute lung inflammation during sepsis [21]. The sirtuins also have pro-respiratory and anti-vascular inflammation actions [22].

However, NAD+ supplies can deplete, especially in old age when NAD+ levels drop due to increased consumption by CD38+ glycohydrolase [23]. SARS-CoV-2 infection may further drop NAD+ levels with increased transcription of the poly-ADP-ribosyl transferases, PARP9, PARP10, PARP 12 and PARP14 [17]. Other conditions known to exhaust NAD+ levels - obesity [24] ARDS (oxidative stress, reduced

perfusion, and endothelial dysfunction) [25] and cytokine storm [26] heightened COVID-19 morbidity and mortality.

Given the strong molecular rationale for success in treating ill elderly SARS-CoV-2 patients together with increasing evidence that lower NAD+ levels in the lung and vascular endothelium contribute to poor COVID-19 outcomes, NAD+ boosters have been suggested as first-line treatments against COVID-19 [17] especially in aged patients [27].

The elderly ill patients chronicled here had persistent fevers, ARDS and/or documented worsening hypoxia with increasing pulmonary infiltrates at the time of NMN cocktail treatment. The three hospitalized cases on average had grossly elevated cytokine levels (CRP ~142 and IL6 ~44) consistent with cytokine storm, with little if any virus (patient #1,4). By way of comparison, in a retrospective multicenter Chinese study of 150 confirmed SARS-CoV-2 cases in which 68 deaths that amounted to 45% of the cases and 82 patients discharged which amounted to 55% of the cases, the average (range) CRP and IL-6 levels of fatal cases respectively was 125(13-230) mg/L and 12(4-31) pgr/mL vs. the discharged cases 35(1-125) mg/L and 7(2-13)pgr/mL. Thus, each of the three hospitalized cases had inflammation levels pre NMN cocktail predicting fatal outcomes. CRP \geq 200 (patient #1, 4) is also reported to be a dire prognosticator [28]. Furthermore, cytokine storm, also seen in SARS, Ebola and dengue fever - an exaggerated proinflammatory response with lymphocytopenia, elevated IL-6 and CRP levels, also frequently predicts the development of life threatening pulmonary, cardiac and hematologic conditions [29].

However, even ill COVID-19 patients can have an undulating course, and the majority of patients (even those who are hospitalized) recover. However, the recent article "Compassionate Use of Remdesivir for Patients with Severe Covid-19" [15], first authored by a Cedars Sinai Medical Center colleague, is a stark reminder that persons with clinical deterioration and ARDS requiring hospitalization with high flow nasal oxygenation (approximately 12 days after symptom onset) are gravely ill. All five patients with this presentation (patients numbered 37 to 41 in their article) fared poorly despite an experimental 10-day course of Remdesivir - one died, one probably died and the three documented survivors each required prolonged 25 plus day hospitalizations. Similarly, in Cedars-Sinai's recent compassionate use case study of Tocilizumab [16], the six cases treated while on supplemental oxygen, one required intubation and the average hospital stay was >10 days (two patients were not yet discharged) as compared to the ≤ 5day hospital stay post NMN cocktail documented here.

In addition to significant inflammatory marker reduction, all cases discussed here exhibited a strong temporal relationship between the administration of the NMN cocktail and fever and symptom resolution. Patient #6, a 78-year-old patient with multiple co-morbidities, who presented just five days post the onset of Covid-19 symptoms, also had his fever disappear and his symptoms improved after 2 days of the NMN cocktail; curiously, his symptoms relapsed several days after his NMN cocktail course was prematurely halted.

At this time, there is no proven outpatient Covid-19 treatment, even for individuals with high risk of poor outcomes or those with bilateral pneumonia. HCQ, AZ, Zn or HCQ alone were administered in 4 out of 9 cases, with a transient, temporal clinical improvement in only one case. Furthermore, HCQ has shown no benefit in three recent randomized clinical trials [30,31]. Azithromycin, a common macrolide antibiotic with known immuno-modulatory and anti-viral properties, was administered to the first three patients. There is no suggestive evidence this drug was of value; in The Recovery Collaborative Group [32], Azithromax did not give any advantage over control. Theoretically, HCQ may have caused eosinophilic pneumonia [33] and contributed to patient #1 and 10's rapid deterioration. However, eosinophilia was never seen on serial complete blood counts. Zinc, a critical mineral that can influence antiviral immunity, particularly in zincdeficient individuals [34] was given pre NMN cocktail to three individuals, but again only one showed a transient, temporal improvement.

Likewise, hospitalized Covid-19 patients on room air or supplemental nasal oxygen have limited options. Remdesivir has a proven benefit of modestly decreasing average hospital stay (13 to 9 days) with no survival benefit [35,36]. Dexamethasone appears effective in lowering fatality rate for hospitalized patients requiring intubation and to a lesser extent those requiring supplemental nasal oxygen but it appears to be harmful to hospitalized and non-hospitalized Covid-19 patients not requiring oxygen [32].

Tocilizumab, an IL-6 receptor inhibitor costing nearly \$3,000 per dose - arrests the entire range of pro and antiinflammatory IL-6 functions so drug timing to block only pro inflammatory IL-6 functions may be difficult. Also, reported side effects of IL-6 receptor inhibitors include hindering the body's ability to fight off the primary infection or others that often follow and also the possibility of increasing the risk of anaphylactic shock and lowerintestinal perforation has been documented [37]. Uncontrolled observational studies on Tocilizumab treatment for COVID-19 looked promising [16] but Roche recently announced preliminary results of a randomized trial on COVID-19 patients with pneumonia showed no benefit [38].

Convalescent plasma and "warp speed" vaccine development is currently being studied for treatment and prophylaxis of SARS-CoV-2 infection respectively, however antibodies may only be partially effective against a rapidly mutating virus [39]. Convalescent plasma was temporally associated with improvement in patient #4, however his subsequent fever, steadily rising inflammatory markers and deteriorating CXR and O2 sats were all promptly reversed by the NMN cocktail. Even in best case scenarios, the most vulnerable individuals (the elderly with comorbidities) have weak or defective immune responses to vaccination and vaccine uptake is predicted to be low (58% stated that they would refuse or were uncertain if they would take the "warp-speed Covid-19 vaccination due to safety concerns [40]).

Despite the decreases in hospitalization and death of up to 30% that may result from appropriate treatment of patients with Remdesivir and dexamethasone, far too many people with Covid-19 are still dying each day. Additionally, a recent study showed antibody levels peak three weeks post infection and then rapidly decline – indicating long lasting immunity – natural or vaccine induced may not be easily attainable [41]. It is our joint responsibility to rapidly design, implement, and complete statistically sound studies of the most promising therapeutic agents against this disease. NMN with nicotinamide (NAM) feedback loop blockers, absorption enhancers and Nrf2 agonists is one such promising therapeutic approach.

Summary / Recommendation

- Acutely ill elderly patients in this case study exhibited a compelling temporal relationship between NAD+ precursor cocktail administration and clinical improvement - more remarkably these cases document unusually rapid clinical turnarounds – an unexpected course of acutely ill older Covid-19 patients with multiple comorbidities, worsening hypoxemia, ARDS and cytokine storm.
- NMN with and without boosters deserves further study as this COVID-19 treatment has a strong molecular rationale for success and can be safely orally administered in outpatients or hospitalized patients where dexamethasone is sometime contraindicated and Remdesivir has at best modest activity.

Declaration of Interest: None to declare; my brother Joel holds the 2015 patent "Resetting biological pathways for defending against and repairing deterioration from human aging".

Acknowledgements: I would like to thank Drs Melamed, Cohen and Sinclair for helpful suggestions for this manuscript, the Robertson Medical Group and Dan Reagan for facilitating off-hour CXRs, Dr Bein for his expert CXR interpretations and Bautista Mendoza, Sherrett Bainton and Nancy Caballero for data collection.

References

- Zhang, H., Ryu, D., Wu, Y., Gariani, K., Wang, X., Luan, P., et al. (2016). NAD⁺ repletion improves mitochondrial and stem cell function and enhances life span in mice. *Science* 352, 1436–1443. doi:10.1126/science.aaf2693
- Grozio A, Mills KF, Yoshino J, Bruzzone S, Sociali G, Tokizane K, Lei HC, Cunningham R, Sasaki Y, Migaud ME, Imai SI. Slc12a8 is a nicotinamide mononucleotide transporter. Nat Metab. 2019 Jan;1(1):47-57. doi: 10.1038/s42255-018-0009
- 3. Irie, J., Inagaki, E., Fujita, M., Nakaya, H., Mitsuishi, M., Yamaguchi, S., et al. (2019). Effect of oral administration of nicotinamide mononucleotide on clinical parameters and nicotinamide metabolite levels in healthy Japanese men. Endocr. J. 67, 153–160. doi: 10.1507/endocrj.EJ19-0313
- 4. Warburg, O., and Christian, W. (1936). Pyridine, the hydrogen transferring element of fermentation

- enzymes. (Pyridine-nucleotide.). Biochemische Zeitschrift 287, 291–328.
- 5. Imai, S., and Yoshino, J. (2013). The importance of NAMPT/NAD/SIRT1 in the systemic regulation of metabolism and ageing. Diabetes Obes. Metab. 15(Suppl. 3), 26–33. doi: 10.1111/dom.12171
- 6. Koyuncu E, Budayeva HG, Cristea IM. Sirtuins are evolutionarily conserved viral restriction factors. 2014mBio 5(6): e02249-14.)
- 7. He M, Chiang HH, Luo H et al. An Acetylation Switch of the NLRP3 Inflammasome Regulates Aging-Associated Chronic Inflammation and Insulin Resistance. Cell Metab. 2020; 31:580-91.e5.
- 8. Gomes AP, Price NL, Ling AJ, Moslehi JJ, Montgomery MK, Rajman L, White JP, Teodoro JS, Wrann CD, Hubbard BP, Mercken EM, Palmeira CM, de Cabo R, Rolo AP, Turner N, Bell EL, Sinclair DA. Declining NAD(+) induces a pseudohypoxic state disrupting nuclear-mitochondrial communication during aging. Cell. 2013 Dec 19;155(7):1624-38. doi: 10.1016/j.cell.2013.11.037. PMID: 24360282; PMCID: PMC4076149.
- Heera, Collin D etal. Coronavirus Infection and PARP Expression Dysregulate the NAD Metabolome: A Potentially Actionable Component of Innate Immunity. bioRxiv preprint doi: https://doi.org/10.1101/2020.04.17.047480. Journal of Biological Chemistry doi: 10.1074/jbc.RA120.015138
- Bitterman, K. J.et. al. Inhibition of Silencing and Accelerated Aging by Nicotinamide, a Putative Negative Regulator of Yeast Sir2 and Human SIRT1 (2002) J. Biol. Chem. 277, 45099-45107
- 11. Grozio, A. et al. Slc12a8 is a nicotinamide mononucleotide transporter. Nat. Metab.1, 47–57 (2019).
- 12. Li B, Cui W, Tan Y et al. Zinc is essential for the transcription function of Nrf2 in human renal tubule cells in vitro and mouse kidney in vivo under the diabetic condition. J Cell Mol Med. 2014;18 (5):895-906. doi:10.1111/jcmm.12239
- 13. Huizenga, R. Dramatic Cytokine Storm Reversal with an Over-the-Counter NMN Cocktail (April 20, 2020). http://dx.doi.org/10.2139/ssrn.3581388
- 14. Bernard GR, Artigas A, Brigham KL et al. The American-European Consensus Conference on ARDS. Am J Respir Crit Care Med. 1994; 149: 818-824
- 15. J. Grein et al. Compassionate Use of Remdesivir for Patients with Severe Covid-19. DOI: 10.1056/NEJMoa2007016
- 16. Stanley C Jordan et al. Compassionate Use of Tocilizumab for Treatment of SARS-CoV-2 Pneumonia, Clinical Infectious Diseases, ciaa812, https://doi.org/10.1093/cid/ciaa812
- 17. Heera, Collin D etal. Coronavirus Infection and PARP Expression Dysregulate the NAD Metabolome: A Potentially Actionable Component of Innate Immunity. bioRxiv preprint doi: https://doi.org/10.1101/2020.04.17.047480.

- 18. Matthew E. Grunewald et al. The coronavirus macrodomain is required to prevent PARP-mediated inhibition of virus replication and enhancement of IFN expression Plos Pathog 2019 15 (5): e1007756
- 19. Koyuncu E, Budayeva HG, Cristea IM. Sirtuins are evolutionarily conserved viral restriction factors. 2014mBio 5(6): e02249-14.)
- 20. Kwon HS, Brent MM, Getachew R et al. Human immunodeficiency virus type 1 Tat protein inhibits the SIRT1 deacetylase and induces T cell hyperactivation. Cell Host Microbe. 2008; 3: 158-67.
- 21. He M, Chiang HH, Luo H et al. An Acetylation Switch of the NLRP3 Inflammasome Regulates Aging-Associated Chronic Inflammation and Insulin Resistance. Cell Metab. 2020; 31:580-91.e5.
- 22. HeY et al. SIRT6 inhibits TNF-alpha induced inflammation of vascular adventitial fibroblasts. Exp Cell Res 2017; 357 188-97.
- 23. Bonkowski MS, Sinclair DA. Slowing ageing by design: the rise of NAD(+) and sirtuin-activating compounds. Nat Rev Mol Cell Biol. 2016; 17: 679-90.
- 24. Tartof SY, et al. Obesity and Mortality Among Patients Diagnosed With COVID-19: Results From an Integrated Health Care Organization Ann Intern Med. 2020;10.7326/M20-3742. doi:10.7326/M20-3742
- 25. Millar FR, et al. The pulmonary endothelium in acute respiratory distress syndrome: insights and therapeutic opportunities. Thorax 2016;71:462-473.
- 26. Kouhpayeh SS et al. The Molecular Story of COVID-19; NAD+ Depletion Addresses All Questions in this Infection. Preprints 2020; 2020030346 (doi: 10.20944/preprints 202003.0346.v1)
- 27. Amber LM, Maeve S. McNamara, David A. Sinclair. Why Does COVID-19 Disproportionately Affect the Elderly? doi: 10.20944/preprints202004.0548.v1
- 28. Petrilli C M et al, Factors associated with hospitalization and critical illness among 4,103 patients with Covid-19 disease in New York City.
- 29. Abdullah Mahmud-Al-Rafat et al. Decoding the enigma of antiviral crisis: Does one target molecule regulate all? Cytokine 115 (2019) 13–23).
- 30. Tang W, et al. Hydroxychloroquine in patients with mainly mild to moderate coronavirus disease 2019:

- open label, randomised controlled trial. BMJ. 2020;369:m1849. [PMID: 32409561] doi:10.1136/bmj.m1849
- 31. Skipper CP et al. Hydroxychloroquine in nonhospitalized adults with early COVID-19. A randomized trial. Ann Intern Med. 2020. [Epub ahead of print]. doi:10.7326/M20-4207
- 32. The RECOVERY Collaborative Group. Dexamethasone in hospitalized patients with Covid-19 preliminary report. N Engl J Med. DOI: 10.1056/NEJMoa2021436.
- 33. Ishiguro Y, et al. Drug-induced acute eosinophilic pneumonia due to hydroxychloroquine in a chilblain lupus patient. J Dermatol. 2019; 46 (10):e356-e357. doi:10.1111/1346-8138.14905
- 34. Read SA. The Role of Zinc in Antiviral Immunity Adv Nutr 2019;10:696–710
- 35. Beigel JH, Tomashek KM, Dodd LE, et al. Remdesivir for the treatment of Covid-19 preliminary report. N Engl J Med. DOI: 10.1056/NEJMoa2007764
- 36. Yeming W et al. Remdesivir in adults with severe COVID-19: a randomised, double-blind, placebo-controlled, multicentre trial. www.thelancet.com April 29, 2020 https://doi.org/10.1016/S0140-6736(20)31022-9
- 37. Physicians Drug Reference (PDR)
- 38. Roche provides an update on the phase III COVACTA trial of Actemra in hospitalised patients with severe COVID-19 associated pneumonia. https://www.roche.com/investors/updates/inv-update-2020-07-29.htm
- 39. Shen-Orr SS, Furman D. Variability in the immune system: of vaccine responses and immune states. Curr Opin Immunol. 2013; 25: 542-7.
- 40. Expectations for a COVID-19 vaccine. Associated Press-NORC Center for Public Affairs. May 2020. Accessed June 30, 2020. http://www.apnorc.org/projects/Pages/Expectati ons-for-a-COVID-19-Vaccine.aspx
- 41. Ibarrondo, FJ et al. Rapid Decay of Anti-SARS-CoV-2 Antibodies in Persons with Mild Covid-19, July 21, 2020. DOI: 10.1056/NEJMc2025179.

<u>Detailed Patient Histories, Treatment Timelines and Serial Chest X-rays available in supplementary index</u>

Patient 1: A 55-year-old white SARS-CoV-2 NAA test positive female complained of seven days of myalgia, chest aching, shortness of breath, cough and high fevers (T max 102° F). Her RA O2 sats were 93-95 and her CXR was normal (Figure 1a). On day 8 her fever increased to 102.5° F and she was prescribed HCQ, AZ and Zn. On day 11 she deteriorated; her clinical status (dyspnea at rest, T max

to 103° F, RA 02 sat 90%) and her CXR (new infiltrates) worsened. She was hospitalized with admission labs (CRP 217 mg/L, Il-6 56 pg/mL, TNF-alpha 7.4 ng/mL and myoglobin >500 ng/mL) predicting a fatal outcome 1 . A repeat RT-PCR SARS-CoV-2 test revealed negligible (<4copies/ μ l) nasopharyngeal virus.

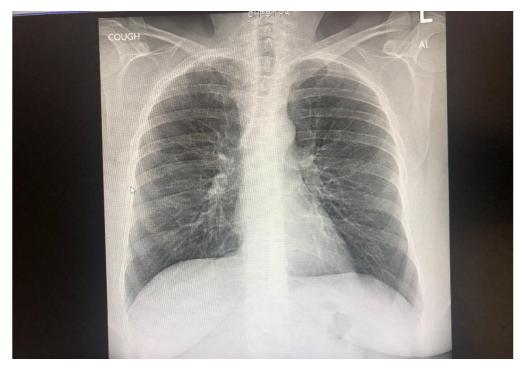

Figure 1a. Day #7 CXR: normal.

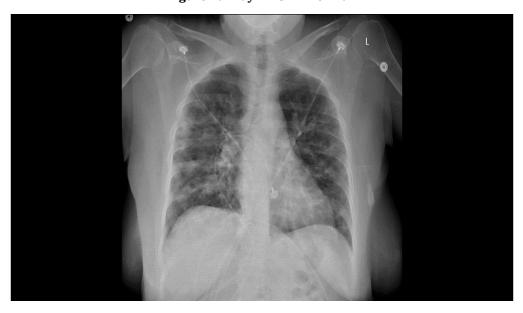

Figure 1b. Day #11 Admission CXR: new bilateral patchy infiltrates throughout both lungs.

Neither Remdesivir nor Tocilizumab was available. Therefore, the NMN cocktail was begun on the evening of day #12. She was unable to sit up in bed to drink the NMN cocktail so her nurse called me to say she had held this initial treatment dose. However, I personally came to the hospital, raised the head of her bed up 30 degrees, and sat

at her bedside while she slowly, over a 30-minute period, sipped the NMN cocktail thru a straw.

12 hours after the initial dose, her RA O2 sat (84%) and CXR worsened (pulmonary infiltrates consistent with ARDS) (Figure 1c). However, her absolute lymphocyte count markedly increased from 291 to 540.

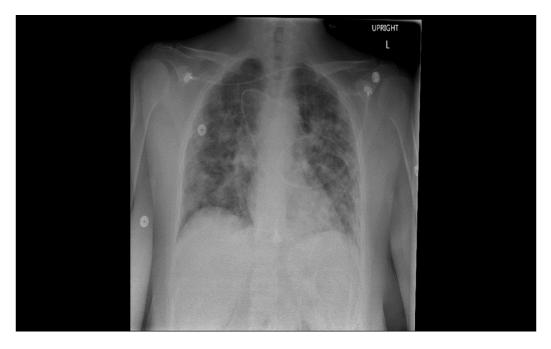

Figure 1c. Day #13 CXR: interval increase in the bilateral pulmonary opacities (12 hours after hospital admission).

36 hours after treatment began (Day #14), her clinical condition dramatically improved:

- Improved clinical condition (fatigue, SOB, cough and abnormal chest sensation were 75% better in 2-3 days, after 2 weeks her temperature resolved in 36 hrs.)
- Potent anti-inflammatory action (CRP and IL-6 both dropped 80% while absolute lymphocytes gained 250% over 5 days)
- Improved oxygenation (RA O2 sat 84 improved to 96% in just 5 days)
- Improvement of CXR in just 4 days (Figure 1c compared with 1d) with near normalization of CXR in 8 days (Figure 1e).
- CRP and IL-6 decreased to 7.4 mg/L and 3.2 pgr/mL in 7 days (-96% and -94% respectively)

C4 D #																			
Symptom Day #	1	2	4	6	7	8	9	10	11	12	13	14	15	16	17	18	20	22	23
Temp (Tmax)	100.2			101.5	102.0	102.5	102.6	102.8	103.0	103.0	103.1	102.3	99.0	98.9	98.3		98.8		98.6
Cough	choking	cough	new cl	hest "ac	he"								reducti	ion cou	gh				
Symptoms				bedride	bedrid	bedride	bedride	bedrid	progres	sive dy	yspnea	walk	walk	walk	walk				Normal
O2 sat RA 5 min					93				89-90	88	84	88	93	94	96		97		97
Covid19 Tests		(+) PCF	₹								(+) PC	R (<4	copies/	uL)			(-) PC	(+)Ig(3/M Ab
Hospital															home 1	0am			
CXR					NL				bilat int	īlt	bilat in	filt			bilat in	filt			bilat inf
											worse				better				better s
Absolute Lymph									490	291	540				1029		1218		
CRP									217	201	193	205	134	69	36		7.4		
IL6									56		52						3.2		
Antibiotics						Hydrox	kychlor	aquine,	Azithro	mycin									
Zinc sulfate Qd						220mg	220mg	220mg	220mg	220mg	220mg	220mg	220mg	220mg	220mg	220mg	220mg	220mg	220mg
NMN/Betaine/NaCl	BID									pm onl	1.67gr	1.67gr	1.67gr	1.67gr	1.67gr	1.67gr	1.67gr	1.67gr	1.67gr

Patient #1 medical history

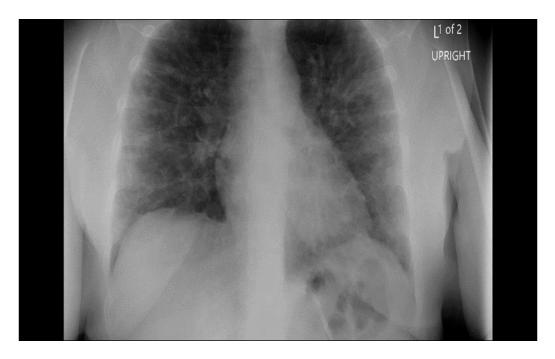

Figure 1d. Day #17 CXR: Improved interstitial and alveolar opacities compared with day #13.

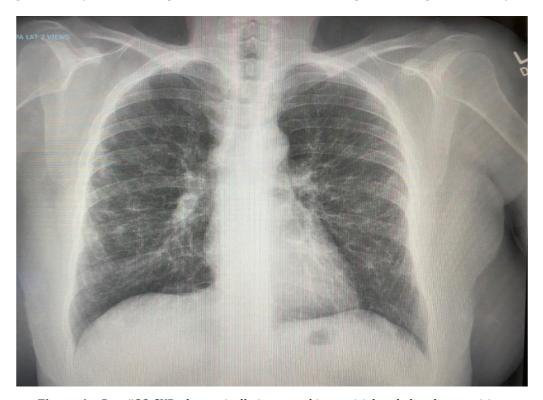

Figure 1e. Day #23 CXR: dramatically improved interstitial and alveolar opacities.

Case 2: A 56-year-old SARS-CoV-2 NAA positive man with cough, chest tightness, dyspnea, diarrhea and HA was prescribed HCQ, AZ and Zn as an outpatient on his 15th consecutive day of fever. At the completion of the 6-day course he became afebrile and his chest pressure and headache improved, however his cough and insomnia continued. Three days later, his fever, HA and chest pressure recurred. He was begun on the NMN cocktail and experienced a prompt response:

His recurrent 2-day fever resolved within 24 hours

- His clinical condition improved in 2-3 days (resolved cough, chest pain, headache)
- Improved oxygenation in three days (RA 02 sat 95 to 96%)
- Anti-inflammatory action in 3 days (CRP dropped from 2.6 to undetectable and absolute lymphocytes increased from 1100 to 1300)
- Probable side effect: patient complained of shaky hands and a "too much caffeine" edginess. These symptoms resolved after 1-2 days off the NMN cocktail.



Patient #2 medical history

Case 3: A 72-year-old woman complained of fever, fatigue, sore throat, cough, HA, anosmia and diarrhea approximately 5 days after her personal assistant came down with a similar constellation of symptoms. She was clinically diagnosed as SARS-COV-2 infected. On symptom day #3, she was seen at her home and begun on HCQ, AZ

and Zn. However, her O2 sat subsequently dropped from 96 to 94% and her symptoms intensified.

She was then treated with the NMN cocktail and experienced a prompt response: Her clinical condition (fourteen-day fever, cough, fatigue and headache) improved in 2-3 days.

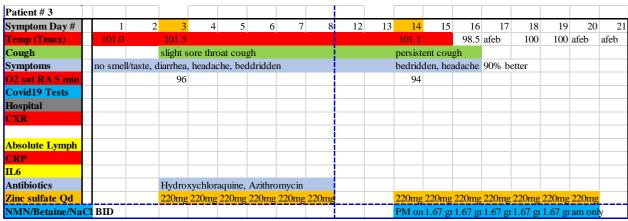

Patient #3 medical history

Case 4: A 79-year-old business man was hospitalized on symptom day #22 with ARDS (Figure 4a), renal failure (Cr 4.6), diabetes, myocarditis and liver failure (AST/ALT 2878/1598) with possible pulmonary embolism.

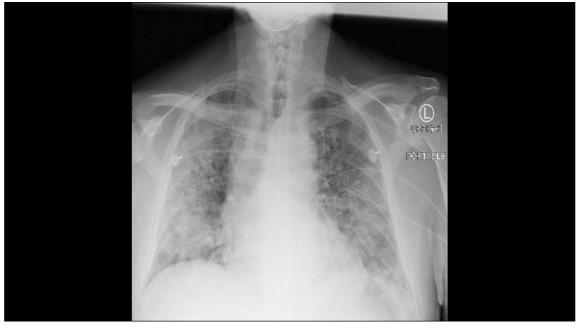

Figure 4a. Day #22 Admission CXR: Bilateral infiltrates consistent with ARDS.

He tested positive for SARS-COV-2 RT-PCR, received high flow nasal O2, empiric antibiotics, anticoagulants and was placed in a convalescent plasma trial on symptom day #24 (Remdesivir was contraindicated given his liver failure). Post convalescent plasma, his high-flow nasal O2 needs, liver failure, renal failure and inflammatory profile improved allowing transfer from the ICU to a floor bed on

symptom day #27. However, over the subsequent 6 days, his condition steadily deteriorated with fever and increased inflammation - on day #32, his oxygenation and CXR (Figure 4b) worsened to the point his family was told by the hospital Covid-19 specialists that ICU transfer was imminent - they recommended Tocilizumab plus Remdesivir be started ASAP.

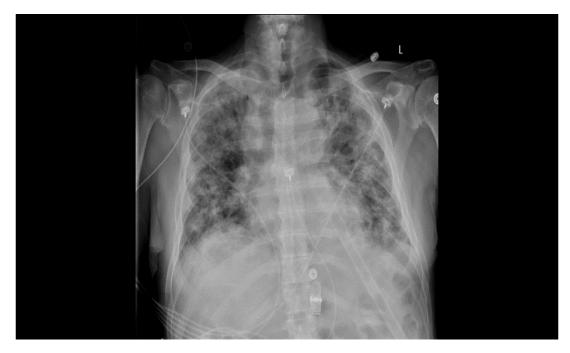

Figure 4b. Day #32 CXR: Increasing bilateral infiltrates, especially in the left lung.

The family requested a second opinion. A nasal PCR test revealed no virus, making persistent viremia unlikely and rendering the Remdesivir recommendation moot. Given the

patient's fear of possible Tocilizumab side effects, the patient opted to first try the NMN cocktail. (Patient #4 medical history).

Patient # 4																					
Symptom Day #	22	23	24	25	26	27	28	29	30	31	32	33	34	35	36	37	38	39	40	47	
Temp (Tmax)	99.1	99.0	Afeb	Afeb	Afeb	101.0	100.0	100.2	100.0	101.8	100.5	99.6	100.8	99.9	99.2	Afeb	Afeb	Afeb	Afeb	Afeb	
Cough																					
Symptoms	bedridd	bedridd	bedride	bedride	bedride	bedride	bedride	bedrid	bedrid	bedride	bedride	bedrid	bedridde	bedride	bedrid	bedrid	sitting	walk	walking	walking	
O2 sat RA	88												<74	75	78	82	84	88	90	95	
O2 suppl %	60	50	45	45	50	65	55	60	60	40	60	60	60	50	50	40	30	nasal c	anula		
L per min	40	35	35	35	35	40	35	30	30	30	30	30	30	25	25	20	20	2	1		
Covid19 Tests	(+) PCF	₹					(+) PC	R					(-) PCR	(-) PCI	(+)Ig(J/M Ab)				
Hospital	ICU AR	RDS, My	ocardit/	is, prob	able Pl	transfer	r to floo	or											home	home	
CXR	bilat infi	l			bilat in	fil	bilat in	fil			bilat inf	il	new	bilat in	fil			bilat in	fil	bilat infi	ıl
					worse	L	same c		#26		worse I	_	medical	same c	/w day	#32		impro	red	sign imp	orov
Absolute Lymph	600					930	920						consult	1450		1270				1900	
DDimer	>20	9.9	8.6	6.2	4.3	3.4	2.8	3.2	3.2	3.1	3.1	3.7	3.7	4.1	3.4	2.8	2.3	2.2		1.1	
Ferritin	34169	10054	5030	3137	2450	1992	1565	1469		1287	1403	1376	1023	1005	1026	954	850			352	
CRP	347		132	101	79	94	139	167	181		192		211	162	142	121	86.3	55	32	0.7	
IL6	26										21			18.4		6.2				4.3	
Antibiotics	doxycy		axone																		
<mark>Convelescent plas</mark> n	na	trial																			
Zinc sulfate Qd		infusion											220mg	220mg	220mg	220mg	, 220mg	, 220mg	220mg	22 <mark>220mg</mark>	
NMN/Betaine/NaC	BID												6 pm on	1.67 gr	1.67 gr	1.67 g	r 1.67 gr	r 1.67 g	r 1.67 gr	1. 1.67 gr	

Patient #4 medical history

- Improved clinical condition (after 8 days his temperature resolved in 36 hrs, after being bed ridden for 5 weeks, he was able to sit in 3 days, walk in 5 days)
- Potent anti-inflammatory action (CRP, IL-6 and D-Dimer were -43, -67 and -24% respectively in first 72 hours)
- Improved oxygenation (RA O2 sat increased from <74 to 90% in just 6 days, with CXR improvement in 5 days (Figure 4b to 4c) and near normalization in 10 days (Fig 4b to 4d)

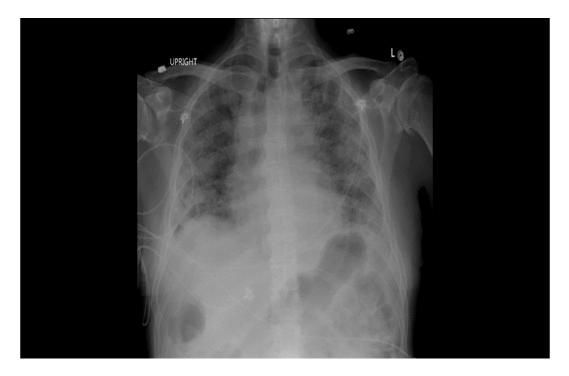

Figure 4c. Day# 39 CXR: interval improvement of the extensive bilateral pulmonary infiltrates.

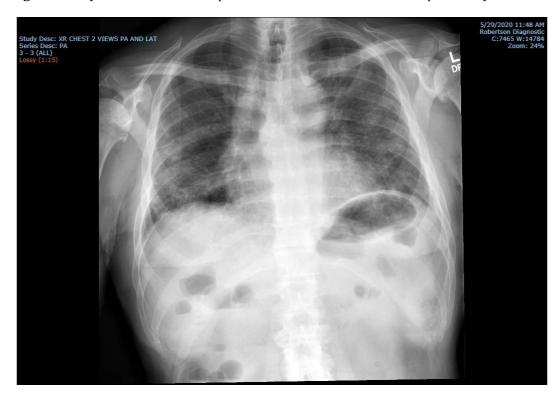

Figure 4d. Day #47 CXR: diffuse infiltrates dramatically resolved.

Case 5: A 52-year female chef (known SARS-CoV-2 NAA positive) was first seen on symptom day #10 complaining of persistent fever, SOB, headache and loss of smell and taste. Her presenting CXR revealed bilateral pneumonia (Figure 5a).

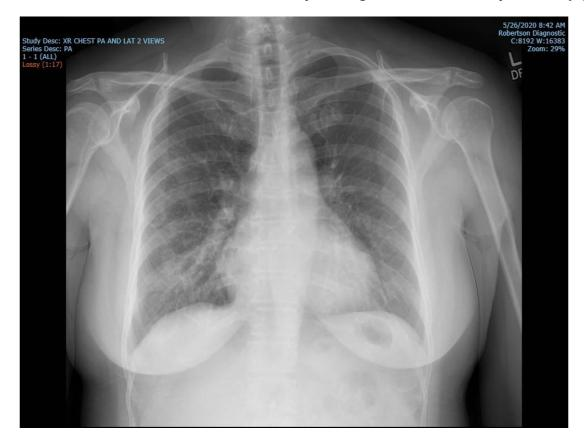

Figure 5a. Day #10 CXR: irregular marginated parenchymal opacities in the R mid and lower lobes and possibly in the left retrocardiac region.

She was begun on the NMN cocktail with a prompt and dramatic response:

- Resolution temperature (afebrile within 48 hours)
- Improved clinical condition (cough, SOB and headache improved "90%" in just 3 days)
- Potent anti-inflammatory action (CRP and IL-6 were 49 and -90% respectively in 6 days)
- Improved oxygenation (RA O2 sat from 95 to 97% in 3 days)
- Decreased CXR parenchymal opacities in 10 days (Figure 5a compared to 5b)

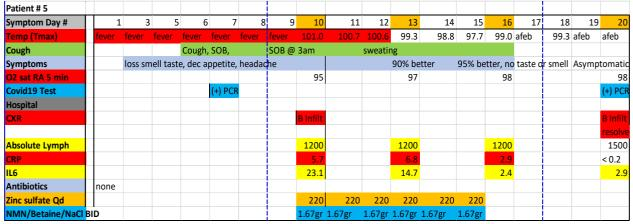

Patient #5 medical history

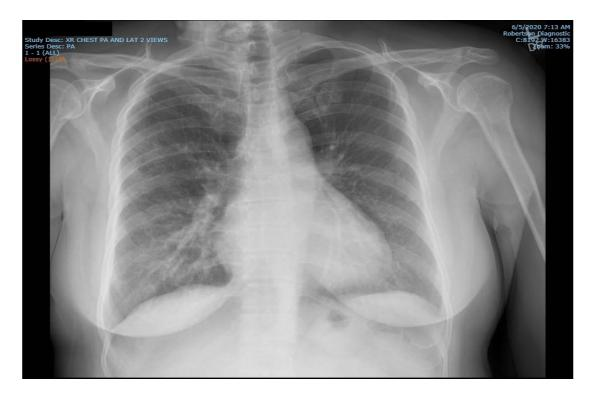

Figure 5b. Day #20 CXR: decreased parenchymal opacities in the R mid and lower lobes; L lung normal.

Case 6: A 78-year-old Latino man, regularly employed in a physically demanding job, presented after contact with known SARS-COV-2 NAA positive family members and 5 days after the onset of suspicious symptoms (new fever,

cough, sore throat and diarrhea). He was a past smoker on medication for hypertension, coronary heart disease and diabetes type 2. His CXR was normal (figure 6a).

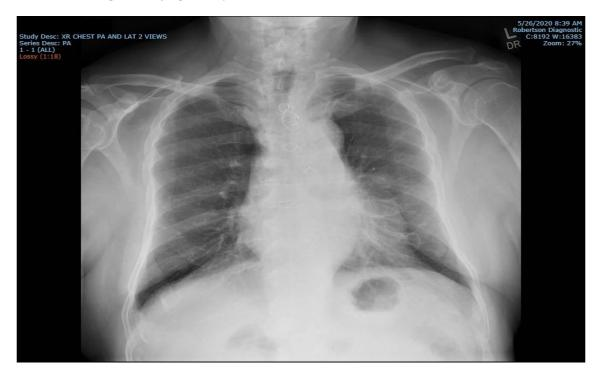

Figure 6a. Day #5 CXR: Normal.

Given his probability of being SARS-CoV-2 positive (confirmed in 72 hrs), together with his co-morbid conditions, he was placed on the NMN cocktail - he noted a prompt response:

- His fever resolved in two days
- His clinical condition partially improved less cough but he was still weak, lightheaded and nauseous and needing a cane (no longer walker) to ambulate.
- His oxygenation improved (RA O2 sat 95 to 97% in 3 days)
- Anti-inflammation effect (IL-6 dropped (-49%) his absolute lymphocytes increased (8%) over 3 days.

His exam on day #8 revealed orthostatic hypotension - he was asked to discontinue his blood pressure medication. On day #10, the family reported his fever had returned, he was unable to get out of bed. His examination on day #11

revealed fever, persistent nausea and benign positional vertigo. Laboratory tests revealed increasing inflammation markers. Via interpreters, he revealed day #8 when told to stop his blood pressure medications, he had also prematurely stopped his NMN cocktail. He felt better over the next several days with the exception of persistent nausea. On day #15 he was afebrile still complaining of

vertigo and nausea but was observed to walk without assistance. A CXR revealed new L mid to upper lung zone peripheral and sub pleural opacifications (Figure 6b). His metformin was discontinued. Over the next 1-2 days the patient's nausea resolved. The patient felt progressively better - on day #21 he felt essentially "100%" and returned to his physically demanding full time job.

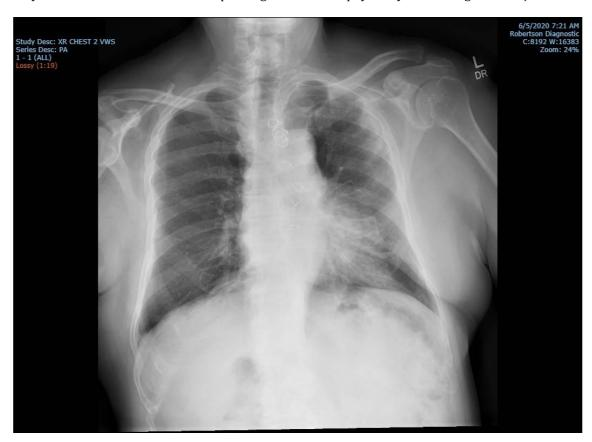

Figure 6b. Day #15 CXR: Peripheral and sub pleural irregular marginated parenchymal opacifications in L mid to upper lung zone.

Patient # 6																									
Symptom Day #	1	2	3	4	5	6	7	8	9	10	11	12	2 13	3	14	15	16	17	7	18	19	20	21		
Temp (Tmax)				fever	101.0	101.0	98.9	97.6	100.7	101.1	100.0	fever	fever			98.5	afeb	afeb	afeb	a	feb	afeb	afeb		
Cough					cough,	sore thr	oat	ortho h	ypotensio	n	N, brief	am conf	fusion?		S	tronge	r, walki	ing bett	er				100%	better	
Symptoms	N, diar	rhea, dia	zzy (nee	ds walk	er now!))		better,	cane to wa	lk	worse,	not walk	ing, ano	psia	N	N (?drı	ıg SE),	vertigo	(?BP	V)			back @	physic	al job
O2 sat RA 5 min					95			97			96					97									
Covid19 Test (-) PCR				(+) PCl	R		88/55			135/80				1	13/69									
Hospital								Metrop	olol DC'd		gluc 12	3			N	Metfor	min DC	"d							
CXR					NI CXI	?		HCTZ	DC'd						n	new int	iltrates								
															P	periphe	ral/sub _l	pleural	infiltr	ates					
Absolute Lymph					1300			1400			1100					1800									
CRP					< 0.2			< 0.2			2					1.3									
IL6					13.3			6.8			19.6					12.3									
Antibiotics																									
Zinc sulfate Qd					220	220	220																		
NMN/Betaine/NaCl B	ID				1.25	1.25	1.25																		

Patient #6 medical history

Case 7: A 61-year-old female first presented to a local ER on symptom day #5 for fever, shortness of breath (SOB), muscle cramps, cough, nausea and diarrhea. CXR was normal (Figure 7a) but a CT chest revealed bilateral patchy

peripheral regions of ground glass opacification. She tested positive for SARS-CoV-2 RT-PCR and was discharged home with no treatment.

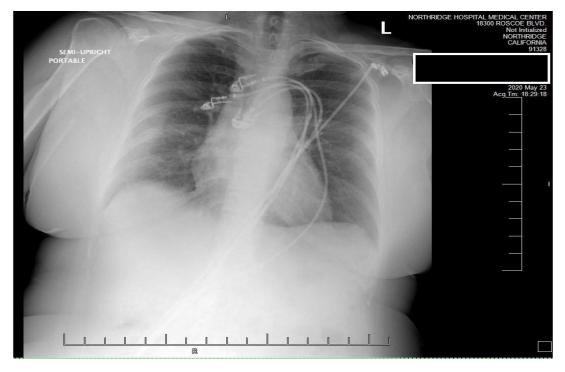

Figure 7a. ER admission CXR: normal.

Her SOB, cough and fever worsened and I first saw her in consultation on symptom day #7 with T=102 and an O2 sat of 95% (Patient #7 medical history). CXR revealed new bilateral pneumonia (Figure 7b).

She was begun on the NMN cocktail with a prompt response:

- She became afebrile within 3 days.
- Her other clinical symptoms (cough, chest pressure, SOB and nausea) improved markedly in the first three days with her diarrhea nearly gone in 6 days
- Improved oxygenation (RA 02 sat 95 to 98 % in 3 days)
- Normalization of CXR by day #24 (Figure 7b compared to 7d). CXR day #17 in part better, in part worse than day #7 CXR (Figure 7b compared to 7c)
- Over the first three days her CRP and IL6 both increased. They were next tested on day #17 and were both markedly decreased

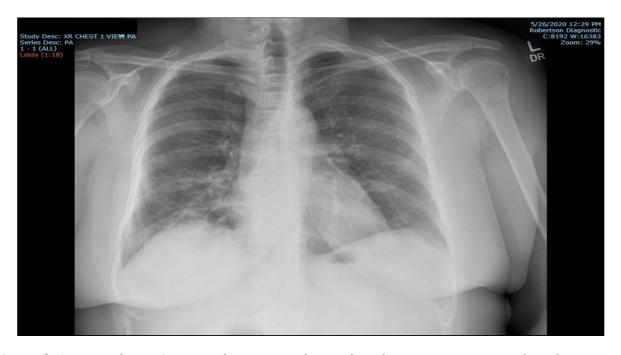

Figure 7b. Symptom day #7 CXR: irregular marginated parenchymal opacities consistent with viral pneumonia

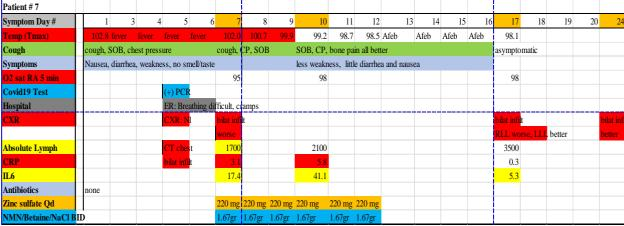

Patient #7 medical history

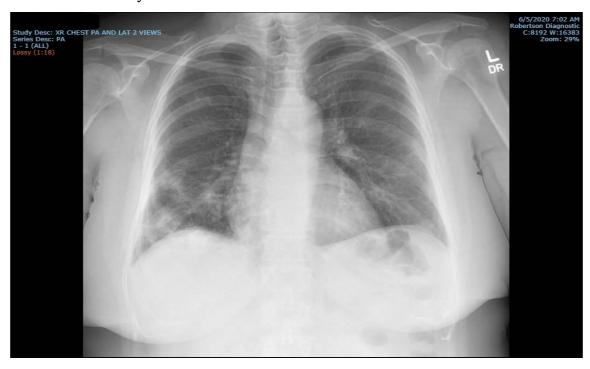

Figure 7c. Day #17 CXR: opacities in the mid to lower lung zone are decreased but increased parenchymal opacification without cavitation R lower lung zone compared with day #7.

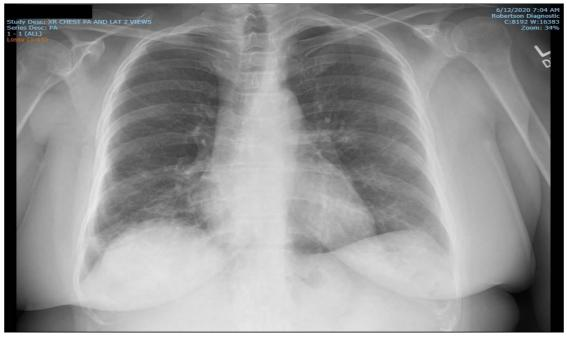

Figure 7d. Day #24 CXR: Deceased parenchymal opacification within the R mid to lower lung zone since day #17, irregular marginated parenchymal opacities.

Case 8: A 60-year-old cab driver was seen on symptom day #12 complaining of 10 days of fever, fatigue, and cough and chest pressure. A CXR revealed bilateral pneumonia (Figure 8a). His nasopharynx SARS-COV-2 NAA test returned positive (Patient #8 medical history).

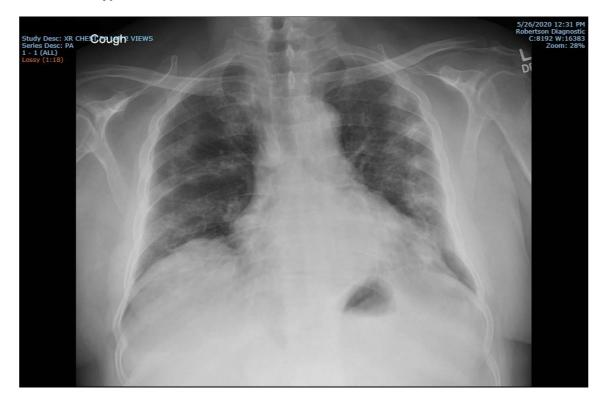

Figure 8a. Symptom day #12 CXR: irregular marginated bilateral parenchymal opacities L>R.

He was begun on the NMN cocktail with a prompt response:

- Resolved temperature (afebrile within 48 hours)
- Improved clinical condition (fatigue, SOB, cough and abnormal chest sensation were 75% better in 2-3 days)
- Potent anti-inflammatory action (CRP, IL-6 and absolute lymphocytes changed -60, -41 and 36% respectively in just 3 days)
- Improved oxygenation (RA O2 sat 93 to 94% in 3 days)
- Modest improvement of CXR in 10 days (Figure 8a compared with 8b).

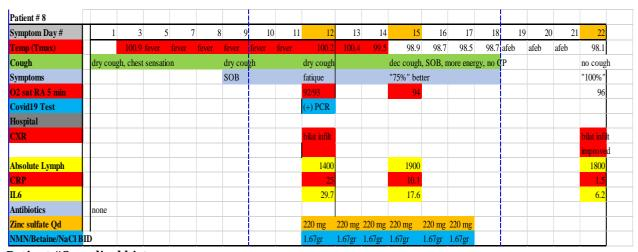

Patient #8 medical history

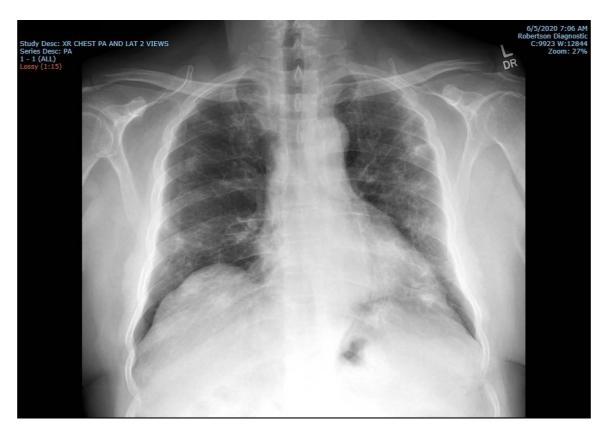

Figure 8b. Day #22 CXR: decreased parenchymal opacification present compared with day #12.

Case 10: A 62-year-old SARS-CoV-2 RT-PCR positive business man was admitted to an outlying hospital on symptom day #14 for fever (104° F) dropping O2 sats (92/93%) and bilateral pneumonia. On the second day of his hospitalization, he was told there was no treatment for his condition. He requested admission to Cedars Sinai Medical Center but the "lateral" Covid-19 positive patient transfer was denied based on hospital protocol. He then left the hospital AMA.

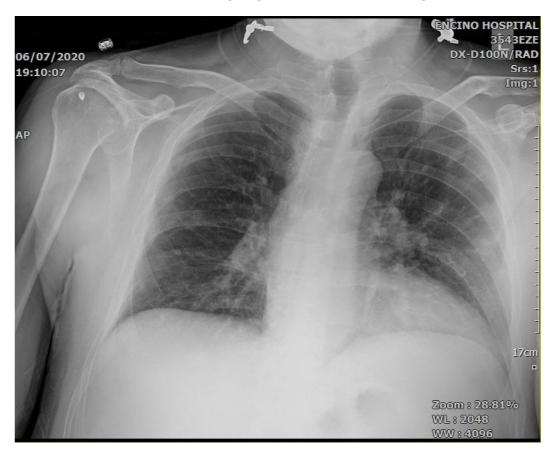

Figure 10a. Day #14 Admission CXR: scattered bilateral infiltrates predominately within the periphery.

He presented to my office with fever to 102° F, cough, extreme exhaustion and hypoxia (O2 sat 92/93%). He was begun on the NMN cocktail with a prompt response:

- Resolved 17-day persistent fever (afebrile within 48 hours)
- Improved clinical condition (17-day fever resolved in 2 days; cough and abnormal chest sensation were 75% better in 2-3 days)
- Improved oxygenation (RA 02 sat 92/93 to 96% in 3 days)
- However, the CXR taken day #19 (after 3 days of NMN cocktail) showed progression of infiltrates compared to the hospital admission CXR (taken 2 days prior to the start of NMN cocktail administration). (Figure 10a compared to 10c and 10d).

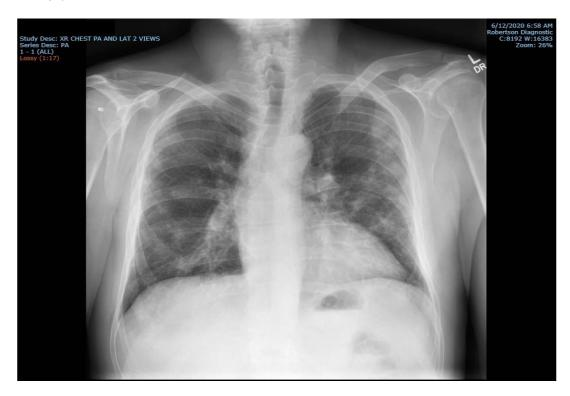

Figure 10b. Day #19 CXR: numerous bilateral ill-defined parenchymal opacities, worse since day #14 CXR.

On day #26 the patient returned for a follow-up. He noted continued improvement:

- He remained afebrile and symptomatically far improved only noting some coughing and profuse night sweats
- His CRP after 9 days of treatment dropped about 50% from baseline but his IL-6 increased dramatically from 59 to 269.
- Improved oxygenation (RA O2 sat 92/93 to 98% after 9 days of treatment)
- Improved CXR (Figure 10b compared to 10c after 9 days of treatment).



Patient #10 medical history

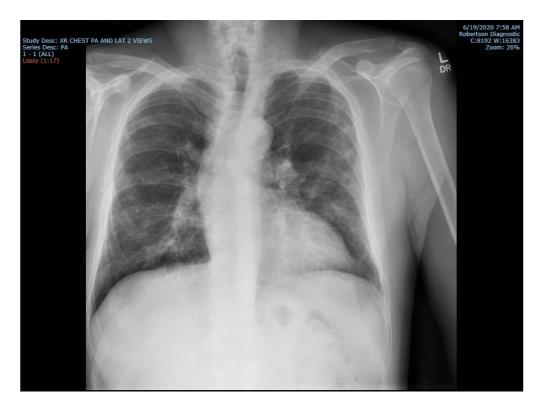

Figure 10c. Day #26 CXR: Significant decrease in bilateral parenchymal opacities compared with symptom day #19.

On day #33 the patient returned for another follow-up. He was completely asymptomatic.

- Anti-inflammatory effect (CRP and IL-6 were 90 and -79% respectively after 17d).
- Near normalization of CXR (Figure 10c compared to 10d after 9 days of treatment).

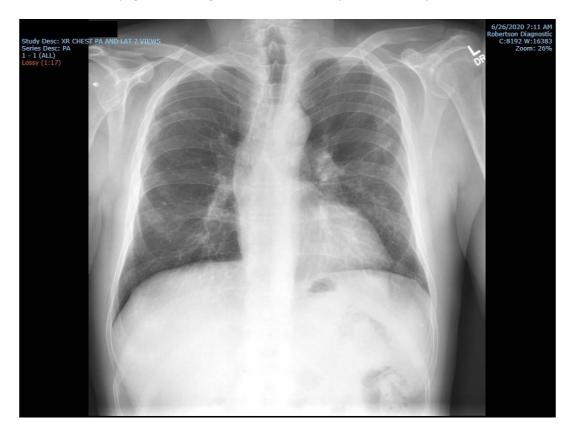

 $\textbf{Figure 10d.} \ \ \text{Day \#33 CXR: further decrease in bilateral parenchymal opacities compared with symptom day \#26.}$

Copyright: © **2021** Huizenga R. This Open Access Article is licensed under a Creative Commons Attribution 4.0 International (CC BY 4.0), which permits unrestricted use, distribution, and reproduction in any medium, provided the original author and source are credited.